

Ataxia-telangiectasia: an important cause of progressive ataxia and primary immunodeficiency in childhood

Ataxia-telangiectasia: uma causa importante de ataxia progressiva e imunodeficiência primária na infância

Gleyson da Cruz Pinto¹, Mara Morelo Rocha Felix², Suely Rodrigues dos Santos³

ABSTRACT

Ataxia-telangiectasia (AT) is a rare autosomal recessive disorder caused by homozygous or compound heterozygous pathogenic variants in the ataxia telangiectasia mutated (ATM) gene, located at the 11q22-23 locus. This gene encodes a serine/ threonine kinase involved in DNA double-strand break repair, genomic stability, cell cycle control, and apoptosis. The clinical manifestations of AT include cerebellar ataxia, oculocutaneous telangiectasia, primary immunodeficiency, and an increased risk of malignancies. The global incidence of AT ranges from 1:40,000 to 1:300,000 live births. In this report, we describe the case of a 6-year-old girl referred to the Medical Genetics Service for investigation of ataxia and primary immunodeficiency. She was the only child of a young, healthy, nonconsanguineous couple, with no family history of similar cases, malformations, or genetic diseases. The proband presented with the typical AT phenotype, including progressive gait ataxia in childhood, oculocutaneous telangiectasia, and primary immunodeficiency. The diagnosis of AT was confirmed through next-generation sequencing of the ATM gene with copy number variation analysis that identified 2 compound heterozygous pathogenic variants.

Keywords: Ataxia-telangiectasia, primary immunodeficiency diseases, DNA breaks, double-stranded, neoplasms.

Introduction

Ataxia-telangiectasia (AT) (OMIM #208900) was first described by Madame Louis-Bar in 1941 as a syndrome characterized by progressive cerebellar

RESUMO

A ataxia-telangiectasia (AT) é uma doença rara de herança autossômica recessiva causada pela presença de variantes patogênicas em homozigose ou heterozigose composta no gene ATM. Este gene, localizado na região cromossômica 11q22-23, codifica uma serina/treonina quinase, cujas funções estão relacionadas ao reparo de quebras de fita dupla do DNA, estabilidade genômica, controle do ciclo celular e apoptose. As manifestações clínicas são caracterizadas por ataxia cerebelar, telangiectasia oculocutânea, imunodeficiência primária e risco aumentado de malignidades. A incidência global de AT é de 1:40.000 a 1:300.000 nascimentos. Probanda, do sexo feminino, 6 anos, encaminhada ao serviço de Genética Médica para investigação de ataxia e imunodeficiência primária. Filha única de casal jovem, saudável, não consanguíneo, sem histórico familiar de outros casos semelhantes, malformações ou doenças genéticas. A probanda apresenta o fenótipo típico de AT com ataxia de marcha progressiva de início na infância, telangiectasia oculocutânea e imunodeficiência primária. O diagnóstico de AT foi confirmado através do sequenciamento por NGS (Next-Generation Sequencing) do gene ATM com análise de CNV (Copy Number Variation) que identificou duas variantes patogênicas em heterozigose composta.

Descritores: Ataxia telangiectasia, doenças da imunodeficiência primária, quebras de DNA de cadeia dupla, neoplasias.

ataxia and oculocutaneous telangiectasia.¹ In 1957, Boder and Sedgwick documented 7 patients from the same family who exhibited increased susceptibility

Submitted: July 2 2024, accepted July 22 2024. Arq Asma Alerg Imunol. 2024;8(2):173-7.

^{1.} Hospital Universitário Gaffrée e Guinle, Serviço de Genética Médica - Rio de Janeiro, RJ, Brazil.

^{2.} Universidade Federal do Estado do Rio de Janeiro, Departamento de Medicina Geral - Rio de Janeiro, RJ, Brazil.

^{3.} Universidade Federal do Estado do Rio de Janeiro, Laboratório de Citogenética - Rio de Janeiro, RJ, Brazil.

to recurrent pulmonary infections in association with the symptoms described above.² That same year, Wells and Shy reported cases of progressive familial choreoathetosis associated with cutaneous telangiectasia.³

AT is a rare autosomal recessive disorder caused by homozygous or compound heterozygous pathogenic variants in the ataxia telangiectasia mutated (*ATM*) gene, located at the 11q22–23 locus.⁴ The ATM protein, a serine/threonine kinase, is involved in several molecular processes, being particularly important in DNA double-strand break repair, genomic stability, cell cycle control, and apoptosis.^{5,6}

The clinical manifestations of AT are multisystemic and generally include progressive cerebellar ataxia in childhood, oculocutaneous telangiectasia, primary immunodeficiency, oculomotor apraxia, and sensitivity to ionizing radiation.⁷ In addition, there is an increased lifetime risk of various neoplasms (such as leukemia and lymphomas), particularly in childhood, and cancers, including breast (in women and men), ovarian, pancreatic, gastric, colorectal, prostatic, and melanoma (Table 1).8 Other findings that have also been described in patients with AT include pulmonary disease, recurrent sinopulmonary infections, diabetes mellitus, growth failure, delayed puberty, and gonadal dysfunction.9-11 The incidence of AT ranges from 1:40,000 to 1:300,000 live births.12 In Brazil, as in other South American countries, the incidence remains unknown due to underreporting.¹³ Here,

Table 1

Neoplasms with increased risk in patients with AT

Type of cancer	Probability
Female breast - invasive ductal carcinoma	2.03
Female breast – ductal carcinoma in situ	1.80
Male breast	1.72
Ovarian	1.57
Pancreatic	4.21
Gastric	2.97
Colorectal	1.49
Prostatic	2.58
Melanoma	1.46

AT = ataxia-telangiectasia. Adapted from Hall et al.8.

we report the case of a patient diagnosed with AT in childhood.

Case report

A 6-year-old girl was referred to the Medical Genetics Service by the Immunology Department for investigation of ataxia and primary immunodeficiency. At age 1, she experienced an episode of bronchiolitis that required hospitalization. At age 2, she began to show progressive cerebellar ataxia and recurrent skin infections secondary to insect bites. Between the ages of 4 and 5, she had recurrent episodes of pneumonia and upper respiratory tract infections, which were treated on an outpatient basis.

The patient was the only child of a healthy, nonconsanguineous couple, with no family history of similar cases, malformations, or genetic diseases. Pregnancy was uneventful, and the patient was delivered vaginally at 39 weeks of gestation, with no signs of perinatal asphyxia (Apgar scores of 9 and 9 at 1 and 5 minutes, respectively). Her birth weight was 2.78 kg (10th-25th percentile), length 47 cm (10th-25th percentile), and head circumference 33 cm (25th-50th percentile), all within normal ranges for the gestational age. There were no perinatal complications, and the patient was discharged from the maternity ward at 2 days old. Neuropsychomotor development milestones during the first year of life were also within the expected range for her age.

Clinical and morphological examination showed normal height, normocephaly, and Tanner stages M1/ P1. However, the patient also exhibited gait ataxia, head tilting, oculomotor apraxia, oculocutaneous telangiectasia (Figure 1), slurred speech, hypoplastic nasal alae, and left clubfoot.

Genetic analysis identified a karyotype of 46,XX [10]. Sequence analysis of the *ATM*, including copy number variation (CNV) analysis, identified two heterozygous pathogenic variants: c.3894dup (p.Ala1299Cysfs*3) and c.3802del (p.Val1268*). Additional examinations of the proband are described in Table 2.

Following initiation of human immunoglobulin (Ig) therapy for immunodeficiency, there was a significant reduction in the frequency of infectious episodes. Despite this, the levels of IgA, IgE, and IgG (including the IgG1, IgG2, and IgG3 subclasses) remained low, whereas α -fetoprotein levels were significantly elevated. Gait ataxia worsened, leading to significant fatigue during ambulation, with a wheelchair being

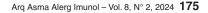

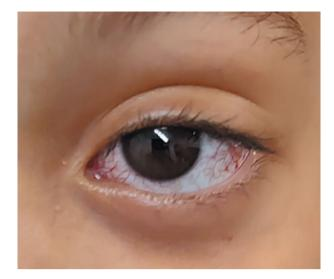

Figure 1 Ocular telangiectasia in the proband

required for distances > 100 m. Additional symptoms included dysphagia for liquids (with frequent choking), sialorrhea, and difficulties with speech, writing, and drawing. Bilateral tympanoplasty was performed to treat recurrent otitis media, yielding good results.

The patient is currently undergoing integrated rehabilitation therapy with a multidisciplinary team, including motor and respiratory physical therapy and nutritional support, as well as interdisciplinary followup involving pediatrics, pulmonology, immunology, genetics, and neurology.

Discussion

The rarity of AT makes its diagnosis challenging. Clinical suspicion should be considered in children who present with early-onset progressive gait ataxia, oculocutaneous telangiectasia, and recurrent sinopulmonary infections. However, AT exhibits phenotypic variability, with some patients manifesting milder symptoms only in adulthood. These cases, referred to as "atypical AT," are generally associated with a longer life expectancy.¹⁴ The diagnosis of AT is primarily based on clinical features and then confirmed through molecular techniques that detect homozygous or compound heterozygous pathogenic variants of the *ATM* gene.¹⁵ In few cases, AT may involve chromosomal alterations, such as translocation between chromosomes 7p and 14q, which can be visualized by karyotyping. It may also involve submicroscopic alterations, such as microdeletions or microduplications in the DNA segment, which can be identified using techniques such as multiplex ligationdependent probe amplification or array comparative genomic hybridization.^{16,17} Furthermore, reports have demonstrated that during karyotyping, the presence of breakage sites in bands 2p11, 2p12, 7p14, 7q35, 14qter, and 22q11-q12 have been implicated in AT, within the detection limits of standard light microscopy.^{18,19}

Table 2

Additional examinations of the proband

Test	Results	Reference ranges
α -Fetoprotein	509.5 µg/L	< 7.5 μg/L
Glucose	77 mg/dL	70-99 mg/dL
Hb1Ac	5.7%	< 5.7%
TSH	3.95 mUI/L	0.9-6.5 m IU/L
Free T4	1.37 ng/dL	0.7-1.8 ng/dL
AST	35 U/L	5-40 U/L
ALT	22 U/L	7-56 U/L
IgA	7 mg/dL	15-250 mg/dL
IgM	45.2 mg/dL	45-300 mg/dL
lgE	< 1 UI/mL	\leq 52 IU/mL
lgG	51 mg/dL	340-1,600 mg/dL
lgG1	47 mg/dL	288-918 mg/dL
lgG2	< 2 mg/dL	44-375 mg/dL
lgG3	6.8 mg/dL	15-85.3 mg/dL
lgG4	0.7 mg/Dl	0.4-99.2 mg/dL
Absolute CD19	27/µL	236-646/µL
CD19%	4.2%	9.7-20.7%
Absolute CD3	399/µL	1,260-2,610/µL
CD3%	61.4%	61.1-77.4%
CH50, Complement	79.61 U/mL	41.68-95.06 U/mL
C3, Complement	139 mg/dL	90-180 mg/dL
C4, Complement	25.2 mg/dL	10-40 mg/dL
Vitamin B12	999 pg/mL	197-771 pg/mL
Anti-HIV antibody	Nonreactive	Nonreactive

The AT phenotype observed in our patient corresponded to that described in the literature, including early-onset progressive gait ataxia, oculocutaneous telangiectasia, oculomotor apraxia, slurred speech, primary immunodeficiency, and recurrent sinopulmonary infections. These findings supported the suspicion and clinical diagnosis of AT. The patient's karyotype was normal, consistent with the lack of consanguinity between the parents and the absence of other cases in the family. However, because this test does not detect microdeletions, microduplications, or submicroscopic rearrangements, the diagnostic investigation was expanded to include sequence analysis of the ATM gene and CNV analysis. This approach identified 2 compound heterozygous pathogenic variants, thereby confirming the diagnosis of AT.

There is currently no treatment for AT, although therapeutic trials are underway.²⁰ Because AT may present a wide variety of clinical manifestations, patients should receive counseling from a multidisciplinary team involving a pediatrician, neurologist, geneticist, immunologist, pulmonologist, endocrinologist, hematologist, oncologist, and nutritionist.²¹ Addressing specific AT-related symptoms is crucial. Patients and parents should be advised to avoid exposure to harmful factors, such as ionizing radiation (unnecessary exposure to sunlight, radiography, and computed tomography), and to monitor for signs or symptoms suggestive of malignancy. Immunizations with inactivated vaccines are safe for all individuals with AT and should be performed to prevent infections. However, rubella vaccination should be avoided in those with severe immunodeficiency due to the increased risk of granuloma formation.22 These measures can improve quality of life, prolong survival, and minimize potentially fatal complications.

Genetic counseling and risk estimation for familial recurrence was not possible because the parents were divorced, precluding the sequencing of the *ATM* gene in both parents to determine whether the proband's pathogenic variants were inherited or the result of a *de novo* mutation. Given that the genetic alterations found in the proband were compound heterozygous, the possibility of new variants cannot be excluded, underscoring the need for parental sequencing. Since AT has an autosomal recessive pattern of inheritance, the couple theoretically has a 25% risk of recurrence with each pregnancy.

References

- Louis-Bar D. Sur un syndrome progressif comprenant des télangiectasies capillaires cutanées et conjonctivales symétriques, à disposition naevoïde et des troubles cérébelleux. Confin Neurol. 1941;4:32-42.
- Boder E, Sedgwick RP. Ataxia-telangiectasia: familial syndrome of progressive cerebellar ataxia, oculocutaneous telangiectasia and frequent pulmonary infection. Univ Southern Calif Med Bull. 1957;9:15-27.
- Wells CE, Shy GM. Progressive familial choreoathetosis with cutaneous telangiectasia. J Neurol Neurosurg Psychiat. 1957;20:98-104.
- Gatti RA, Berkel I, Boder E, Braedt G, Charmley P, Concannon P, et al. Localization of an ataxia-telangiectasia gene to chromosome 11q22-23. Nature. 1988;336(6199):577-80.
- Lee JH, Paull TT. Cellular functions of the protein kinase ATM and their relevance to human disease. Nat Rev Mol Cell Biol. 2021:796-814.
- Blackford AN, Jackson SP. ATM, ATR, and DNA-PK: The Trinity at the Heart of the DNA Damage Response. Mol Cell. 2017;66(6):801-17.
- Amirifar P, Ranjouri MR, Yazdani R, Abolhassani H, Aghamohammadi A. Ataxia-telangiectasia: A review of clinical features and molecular pathology. Pediatr Allergy Immunol. 2019 May;30(3):277-88.
- Hall MJ, Bernhisel R, Hughes E, Larson K, Rosenthal ET, Singh NA, et al. Germline Pathogenic Variants in the Ataxia Telangiectasia Mutated (ATM) Gene are Associated with High and Moderate Risks for Multiple Cancers. Cancer Prev Res (Phila). 2021 Apr;14(4):433-40.
- McGrath-Morrow SA, Rothblum-Oviatt CC, Wright J, Schlechter H, Lefton-Greif MA, Natale VA, et al. Multidisciplinary Management of Ataxia Telangiectasia: Current Perspectives. J Multidiscip Healthc. 2021 Jun 28;14:1637-44.
- Donath H, Hess U, Kieslich M, Theis M, Ohlenschläger U, Schubert R, et al. Diabetes in Patients With Ataxia Telangiectasia: A National Cohort Study. Front Pediatr. 2020;8:317.
- Nissenkorn A, Levy-Shraga Y, Banet-Levi Y, Lahad A, Sarouk I, Modan-Moses D. Endocrine abnormalities in ataxia telangiectasia: findings from a national cohort. Pediatr Res. 2016;79(6):889-94.
- Rothblum-Oviatt C, Wright J, Lefton-Greif MA, McGrath-Morrow SA, Crawford TO, Lederman HM. Ataxia telangiectasia: a review. Orphanet J Rare Dis. 2016;11(1):159.
- Petley E, Yule A, Alexander S, Ojha S, Whitehouse WP. The natural history of ataxia-telangiectasia (A-T): A systematic review. PLoS One. 2022 Mar 15;17(3):e0264177.
- Lee HY, Jang DH, Kim JW, Lee DW, Jang JH, Joo J. Compound heterozygous variants including a novel copy number variation in a child with atypical ataxia-telangiectasia: a case report. BMC Med Genomics. 2021;14(1):204.
- Shamriz O. Novel Approach for Screening and Early Diagnosis of Ataxia-Telangiectasia. J Allergy Clin Immunol Pract. 2021;9(2):733-4.
- Cavalieri S, Funaro A, Pappi P, Migone N, Gatti RA, Brusco A. Large genomic mutations within the ATM gene detected by MLPA, including a duplication of 41 kb from exon 4 to 20. Ann Hum Genet. 2008 Jan;72(Pt 1):10-8.
- Moeini Shad T, Yazdani R, Amirifar P, Delavari S, Heidarzadeh Arani M, Mahdaviani SA, et al. Atypical Ataxia Presentation in Variant Ataxia Telangiectasia: Iranian Case-Series and Review of the Literature. Front Immunol. 2022 Jan 14;12:779502.
- Gatti RA, Aurias A, Griscelli C, et al. Translocations involving chromosomes 2p and 22q in ataxia-telangiectasia. Dis Markers. 1985;3:169-95.
- Aurias A, Dutrillaux B. A possible new type of chromosome rearrangement: telomere-centromere translocation (tct) followed by double duplication. Hum Genet. 1986;72:25-6.

- Veenhuis SJG, van Os NJH, Janssen AJWM, van Gerven MHJC, Coene KLM, Engelke UFH, et al. Nicotinamide Riboside Improves Ataxia Scores and Immunoglobulin Levels in Ataxia Telangiectasia. Mov Disord. 2021 Dec;36(12):2951-7.
- van Os NJH, Haaxma CA, van der Flier M, Merkus PJFM, van Deuren M, de Groot IJM, et al.; A-T Study Group. Ataxia-telangiectasia: recommendations for multidisciplinary treatment. Dev Med Child Neurol. 2017 Jul;59(7):680-9.
- Buchbinder D, Hauck F, Albert MH, Rack A, Bakhtiar S, Shcherbina A, et al. Rubella Virus-Associated Cutaneous Granulomatous Disease: a Unique Complication in Immune-Deficient Patients, Not Limited to DNA Repair Disorders. J Clin Immunol. 2019 Jan;39(1):81-9.

No conflicts of interest declared concerning the publication of this article.

Corresponding author: Gleyson da Cruz Pinto E-mail: g22cruz@gmail.com